Case report

BioMed Central

Toxicity risk of non-target organs at risk receiving low-dose radiation: case report

Pei-Wei Shueng^{1,8,9}, Shih-Chiang Lin², Hou-Tai Chang³, Ngot-Swan Chong¹, Yu-Jen Chen^{4,5}, Li-Ying Wang⁶, Yen-Ping Hsieh⁷ and Chen-Hsi Hsieh^{*1,4}

Address: ¹Department of Radiation Oncology, Far Eastern Memorial Hospital, Taipei, Taiwan, ²Department of hematology, Far Eastern Memorial Hospital, Taipei, Taiwan, ³Department of Chest Medicine, Division of Internal Medicine, Far Eastern Memorial Hospital, Taipei, Taiwan, ⁴Institute of Traditional Medicine, School of Medicine, National Yang-Ming University, Taipei, Taiwan, ⁵Department of Radiation Oncology, Mackay Memorial Hospital, Taipei, Taiwan, ⁶School and Graduate Institute of Physical Therapy, College of Medicine, National Taiwan University, Taipei, Taiwan, ⁷Department of Healthcare Administration, Asia University, Taichung, Taiwan, ⁸Department of Radiation Oncology, National Defense Medical Center, Taiwan and ⁹General Education Center, Oriental Technology Institute, Taiwan

Email: Pei-Wei Shueng - shueng@hotmail.com; Shih-Chiang Lin - pigchiang@yahoo.com.tw; Hou-Tai Chang - houtai38@gmail.com; Ngot-Swan Chong - nschong@mail.femh.org.tw; Yu-Jen Chen - chenmdphd@yahoo.com; Li-Ying Wang - liying@ntu.edu.tw; Yen-Ping Hsieh - fannyhsieh@hotmail.com; Chen-Hsi Hsieh* - chenci28@ms49.hinet.net

* Corresponding author

Published: 31 December 2009

Radiation Oncology 2009, 4:71 doi:10.1186/1748-717X-4-71

This article is available from: http://www.ro-journal.com/content/4/1/71

© 2009 Shueng et al; licensee BioMed Central Ltd.

This is an Open Access article distributed under the terms of the Creative Commons Attribution License (<u>http://creativecommons.org/licenses/by/2.0</u>), which permits unrestricted use, distribution, and reproduction in any medium, provided the original work is properly cited.

Received: 8 October 2009 Accepted: 31 December 2009

Abstract

The spine is the most common site for bone metastases. Radiation therapy is a common treatment for palliation of pain and for prevention or treatment of spinal cord compression. Helical tomotherapy (HT), a new image-guided intensity modulated radiotherapy (IMRT), delivers highly conformal dose distributions and provides an impressive ability to spare adjacent organs at risk, thus increasing the local control of spinal column metastases and decreasing the potential risk of critical organs under treatment. However, there are a lot of non-target organs at risk (OARs) occupied by low dose with underestimate in this modern rotational IMRT treatment. Herein, we report a case of a pathologic compression fracture of the T9 vertebra in a 55-year-old patient with cholangiocarcinoma. The patient underwent HT at a dose of 30 Gy/10 fractions delivered to T8-T10 for symptom relief. Two weeks after the radiotherapy had been completed, the first course of chemotherapy comprising gemcitabine, fluorouracil, and leucovorin was administered. After two weeks of chemotherapy, however, the patient developed progressive dyspnea. A computed tomography scan of the chest revealed an interstitial pattern with traction bronchiectasis, diffuse ground-glass opacities, and cystic change with fibrosis. Acute radiation pneumonitis was diagnosed. Oncologists should be alert to the potential risk of radiation toxicities caused by low dose offtargets and abscopal effects even with highly conformal radiotherapy.

Background

Intensity-modulated radiotherapy (IMRT) is a powerful tool which enabled us to achieve desired dose to tumor and reducing radiation doses to critical structures simultaneously. The encouraging and safety results of patients with various sites of malignancies in the thoracic region treated by IMRT have been reported recently [1]. In addition, Gong et al. reported conventionally-fractionated image-guided intensity modulated radiotherapy (IG-IMRT) is a safe and effective treatment for cancer spinal metastasis [2].

Helical tomotherapy (HT) is a new CT-based rotational intensity modulated radiotherapy that can deliver highly conformal dose distributions with an ability to spare critical organs from radiation exposure [3]. HT is also effective and feasible for patients with multiple metastatic diseases [4].

Radiation recall phenomenon is characterized by an inflammatory reaction within the previously treated radiation field during chemotherapy treatment [5]. In humans, longer-range effects of radiotherapy occurring within or between tissues are referred to as abscopal, outof-field, or distant bystander responses [6].

A combination of gemcitabine, 5-fluorouracil (5-FU), and leucovorin (LV) is effective in patients with unresectable or metastatic biliary tract or gallbladder adenocarcinoma [7]. Gemcitabine chemotherapy, however, can cause radiation recall followed by standard radiation therapy [8].

Herein, we present a case of radiation recall pneumonitis with simultaneous abscopal effects following highly conformal HT and gencitabine-based chemotherapy for metastatic spine lesion in a patient with metastatic cholangiocarcinoma.

Case presentation

In August, 2008, a 55-year-old man presented to the neurosurgical outpatient department of with a 2-month history of progressive claudication. The lumbar (L) -spine X-

ray revealed an osteolytic lesion in the convex posterior border of the L3 vertebra. Magnetic resonance imaging (MRI) of the spine demonstrated a pathologic compression fracture with spinal canal stenosis of the thoracic (T) 9 and L3 vertebrae. Abdominal ultrasound and abdominal computed tomography (CT) scan both revealed a tumor in the left lobe of the liver. A complete blood workup showed an elevated carcinoembryonic antigen (CEA) level (33.9 ng/dl). An echo-guided biopsy of the liver tumor was performed. Histopathologic examination of the biopsy specimen showed adenocarcinoma with positive CK7 and CEA, findings compatible with primary cholangiocarcinoma. The patient underwent a left lateral sectionectomy. The pathologic diagnosis was moderately differentiated cholangiocarcinoma. Two weeks after the operation, HT with 30 Gy/10 fractions was delivered to T8-T10 for symptom relief [9]. The vertebral bodies of T8-T10 were delineated as the clinical target volume (CTV). The planning target volume (PTV) was defined as the CTV plus a 3-mm margin for tumor motion and setup uncertainty. The contoured organs at risk (OARs), dose constraints/penalty functions and planning parameters are listed in Tables 1. The field width, pitch, and modulation factor (MF) used were 2.5 cm, 0.32, and 3.0, respectively. Two weeks after the radiotherapy had been completed, the first course of gemcitabine, fluorouracil, and leucovorin was delivered. After two weeks of chemotherapy, however, the patient developed progressive dyspnea. Chest X-ray showed diffuse reticular interstitial processes in both lungs. Atypical infection was suspected. The patient was transferred to the Medical Intensive Care Unit with intubation. The blood cultures, sputum cultures, and fungus cultures were all negative. Bronchoscopy to investigate the pneumonitis was not performed at the request

Table I: The contoured organs at risk (OARs), dose constraints/penalty functions and planning parameters of plan was listed as below

Tumor	Importance	Max Dose Constraint [Gy]	Max Dose Penalty	DVH vol [%]	DVH dose [Gy]	DVH dose [Gy]	Min Dose Penalty
PTV_T8- T10_30Gy	50	30.00	800	95	30.00	30.00	100
Sensitive Structure	Importance	Max Dose Constraint [Gy]	Max Dose Penalty	DVH vol [%]	DVH dose [Gy]	DVH Point Penalty	
Right lung	10	30.00	5	2	10.00	20	
Left lung	10	30.00	5	I	15.00	20	
Spinal cord	40	20.00	40	45	5.00	40	
Heart	10	26.00	10	20	5.00	15	
Spleen	5	7.00	5	10	2.00	5	
Stomach	I	13.00	5	10	2.00	5	
Ring*	1	30.00	50	3	28.00	20	

Abbriviations:

PTV = Planning target volume; Max = maximal; Min = minimal; DVH = dose-volume histogram; Vol = volume.

*The ring was a dummy structure surrounded PTV with an outer margin 2.5 cm, and a gap of 2 mm from PTV.

of the patient's family. Follow-up chest CT revealed a diffuse irregular interlobular thickness and honeycombing of both lungs (Figure 1) indicative of chronic fibrotic change. The fibrotic change in both lungs in transverse view was compatible with low dose irradiation of non-target OARs (Figure 2 and 3). Acute radiation pneumonitis was diagnosed. The following empirical antibiotics were administered: Pisutam (2.25 mg) (China Chemical & Pharmaceutical CO., LTD., Taiwan) 2 vial i.v.d. q8 h; Cravit® (500 mg) (Sanofi-Aventis Deutschland GmbH, Germany) 750 mg i.v.d. qd; and Sevatrim[®] (480 mg) (Swiss Pharmaceutical CO., LTD., Taiwan) 3 vial i.v.d. q12 h. Steroid therapy comprising methylprednisolone (40 mg), 20 mg iv. q8 h was administered for inflammatory lung disease. The patient also received antioxidants and supportive treatment simultaneously. After one month in the intensive care unit, the patient stabilized and was transferred to the hematology ward for further care.

Discussion

Radiation therapy (RT) is a common and safe treatment to relieve pain of symptomatic osseous metastases. In addition, RT is reserved for palliation of prevention or treatment of spinal cord compression. Generally, RT focuses on limited area for symptom relief. However, RT also is safe and effective for multiple symptomatic osseous met-

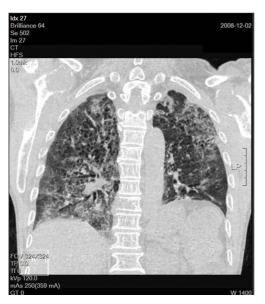

Figure I

Chest computed tomography (CT) post intubation in the MICU shows interstitial pattern with traction bronchiectasis, opacities and a diffuse ground-glass pattern, bleb formation in marginal areas, airspace consolidation and fibrosis in the bilateral lung fields. The coronal views of chest CT.

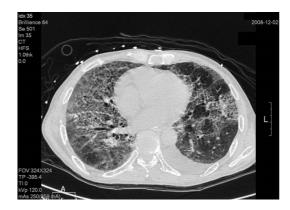

Figure 2

Chest computed tomography (CT) post intubation in the MICU shows interstitial pattern with traction bronchiectasis, opacities and a diffuse ground-glass pattern, bleb formation in marginal areas, airspace consolidation and fibrosis in the bilateral lung fields. The transverse views of chest CT.

astatic patients as multi-fractionated wide-field radiation therapy (MF-WFRT) [10].

Radiation pneumonitis in patients undergoing treatment for lung cancer has been shown to be associated with a V20 > 20%, where V20 represents the percentage of lung volume receiving at least 20 Gy [11], and a mean lung dose > 13.6 Gy [12]. The V20 and mean lung dose in our patient were 1% and 2.7 Gy, respectively. Therefore, our plan was a safe protocol for palliative treatment of metastatic bone disease. Although the low dose around the irradiation target is usually overlooked, such as the V5 in the plan presented here (Figure 3) which was only 20%, it can potentially induce severe radiation toxicity (Figure 2).

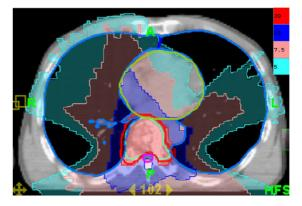

Figure 3

The dose distribution of radiotherapy designed for tomotherapy. The transverse view of low dose distribution is compatible with the recall radiation pneumonitis area. Although rare, gemcitabine can induce radiation recall reactions [13]. The time from gemcitabine administration to the manifestation of recall reaction ranges from 3 days to 8 months [8]. Our patient suffered from severe pulmonary toxicity 2 weeks after gemcitabine administration. Radiographic findings characteristic of radiation-induced pulmonary changes include ground-glass opacities with irregular linear opacity and interstitial thickening [14]. In our patient, the opacities with ground-glass pattern and bleb formation in the transverse views of chest CT (Figure 2) confined in the previous low dose non-target OAR field (Figure 3) indicate radiation pneumonitis recalled by gemcitabine. The diffuse irregular interlobular thickness and honeycombing of both lungs in the chest CT (Figure 1) are compatible with radiation-induced pulmonary changes, although no radiaiton was directed to these fields (Figure 4).

Khan *et al.*,[15] reported that when rat lung was partially irradiated, micronucleus formation was observed in nonirradiated areas of the lung, indicating DNA damage at these non-irradiated sites. In humans, abscopal events such as bilateral pneumonitis have been observed in humans after unilateral irradiation [16]. Additionally, a survival benefit of local control by simultaneous thoracic radiochemotherapy in the case of improved distant control due to chemotherapy and prophylactic cranial irradiation has been reported [17]. These long-range bystander responses have also been studied in a lung reconstruction model in which levels of the phosphorylated histone variant γ H2AX, a marker of double-strand break (DSBs), were

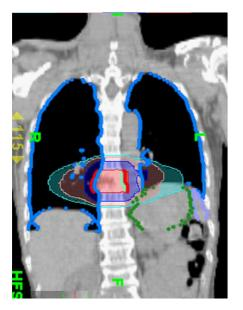



found to be increased, reaching a maximum by 12 to 48 h after irradiation, followed by a gradual decrease over the 7-day time course [18]. Biomolecules known to be involved in bystander responses include interleukin 6 (Il-6), Il-8, transforming growth factor-β1 (TGF-β1), and tumor necrosis factor- α (TNF α), reactive oxygen species (ROS), and reactive nitrogen species [19]. Recently, the correlation between TGF-B1 and developing radiation pneumonitis has been reported [20] and the observation could also partially response to the contribution of biomolecules on bystander responses. When distant bystander responses to radiotherapy occur during cancer treatment that the potential lung injury could be happened. If subsequent treatment is radiation recall agents that it could induce nearly fatal interstitial lung disease as the case we present here.

The low dose irradiation to non-target OARs noted in this patient is not unique to tomotherapy, rather it can occur with any technique that creates a relatively large low dose volume such as multifield IMRT, volumetric arc therapies or stereotactic radiation therapy (SRT). For example, inhomogeneity corrections have a large influence on the dose delivered to the PTV and OARs for SRT of lung tumors [21]. SRT allows for the minimization of normal tissue volume exposed to high radiation dose that is to minimize toxicity while maximizing tumor control [22]. However, even in SRT, the large amount of low dose irradiation to non-target OARs, the incidence of lung toxicity can become high has been reported by Yamashita et al. [23] Oncologists should be alert to the potential risk of low dose irradiation of non-target OARs when reviewing plans in the lung. It is important to review the low dose volumes and include the low dose volumes in the dose distribution, especially if there is a plan to give chemotherapy. Also, in cases in which there is a chance of recall within the thorax, a static field Posterior-Anterior (PA) or AP/PA, or a three-dimensional conformal radiation therapy (3DCRT) approach with fewer beams and smaller irradiated volume may be preferred for palliative (or radical treatment) to avoid this problem. In addition, even with volumetric or helical arc therapy, strong penalty functions on the lung could reduce the volume of the lung receiving even low doses.

Conclusion

Non-target OARs can be impacted by arc therapy because of the low dose bath phenomenon. These effects can be magnified by agents known or unknown to be associated with recall effects. Optimization of planning should be considered in these situations.

Consent

Written informed consent was obtained from the patient for publication of this case report and any accompanying images. A copy of the written consent is available for review by the Editor-in-Chief of this journal.

Competing interests

The authors declare that they have no competing interests.

Authors' contributions

CH Hsieh and PW Shueng carried out all CT evaluations, study design, target delineations and interpretation of the study. CH Hsieh drafted the manuscript. SC Lin and HT Chang took care of patient. NS Chong participated in data of planning preparation. YJ Chen participated in manuscript preparation. LY Wang and YP Hsieh gave advice on the work. All authors read and approved the final manuscript.

Acknowledgements

The authors thank Hsing-Yi Lee M.S. for her assistance with radiation planning and management of images. This study was supported by grants of Far Eastern Memorial Hospital (FEMH-97-C-045), Taiwan.

References

- Kataria T, Rawat S, Sinha SN, Garg C, Bhalla NK, Negi PS: Dose reduction to normal tissues as compared to the gross tumor by using intensity modulated radiotherapy in thoracic malignancies. *Radiat Oncol* 2006, 1:31.
- 2. Gong Y, Wang J, Bai S, Jiang X, Xu F: Conventionally-fractionated image-guided intensity modulated radiotherapy (IG-IMRT): a safe and effective treatment for cancer spinal metastasis. *Radiat Oncol* 2008, **3**:11.
- Shueng PW, Lin SC, Chong NS, Lee HY, Tien HJ, Wu LJ, Chen CA, Lee JJ, Hsieh CH: Total marrow irradiation with helical tomotherapy for bone marrow transplantation of multiple myeloma: first experience in Asia. *Technol Cancer Res Treat* 2009, 8:29-38.
- Lee IJ, Seong J, Lee CG, Kim YB, Keum KC, Suh CO, Kim GE, Cho J: Early clinical experience and outcome of helical tomotherapy for multiple metastatic lesions. Int J Radiat Oncol Biol Phys 2009, 73:1517-24.
- Schwarte S, Wagner K, Karstens JH, Bremer M: Radiation recall pneumonitis induced by gemcitabine. Strahlenther Onkol 2007, 183:215-7.
- Kaminski JM, Shinohara E, Summers JB, Niermann KJ, Morimoto A, Brousal J: The controversial abscopal effect. Cancer Treat Rev 2005, 31:159-72.
- Alberts SR, Al-Khatib H, Mahoney MR, Burgart L, Cera PJ, Flynn PJ, Finch TR, Levitt R, Windschitl HE, Knost JA, Tschetter LK: Gemcitabine, 5-fluorouracil, and leucovorin in advanced biliary tract and gallbladder carcinoma: a North Central Cancer Treatment Group phase II trial. *Cancer* 2005, 103:111-8.
- Jeter MD, Janne PA, Brooks S, Burstein HJ, Wen P, Fuchs CS, Loeffler JS, Devlin PM, Salgia R: Gemcitabine-induced radiation recall. Int J Radiat Oncol Biol Phys 2002, 53:394-400.
- Ben-Josef E, Shamsa F, Williams AO, Porter AT: Radiotherapeutic management of osseous metastases: a survey of current patterns of care. Int J Radiat Oncol Biol Phys 1998, 40:915-21.
- Hayashi S, Hoshi H, Iida T, Kajiura Y: Multi-fractionated wide-field radiation therapy for palliation of multiple symptomatic bone metastases from solid tumors. Radiat Med 1999, 17:411-6.
- 11. Tsujino K, Hirota S, Endo M, Obayashi K, Kotani Y, Satouchi M, Kado T, Takada Y: Predictive value of dose-volume histogram parameters for predicting radiation pneumonitis after concurrent chemoradiation for lung cancer. Int J Radiat Oncol Biol Phys 2003, 55:110-5.
- Belderbos JS, Heemsbergen WD, De Jaeger K, Baas P, Lebesque JV: Final results of a Phase I/II dose escalation trial in non-smallcell lung cancer using three-dimensional conformal radiotherapy. Int J Radiat Oncol Biol Phys 2006, 66:126-34.

- Friedlander PA, Bansal R, Schwartz L, Wagman R, Posner J, Kemeny N: Gemcitabine-related radiation recall preferentially involves internal tissue and organs. *Cancer* 2004, 100:1793-9.
- Choi YW, Munden RF, Erasmus JJ, Park KJ, Chung WK, Jeon SC, Park CK: Effects of radiation therapy on the lung: radiologic appearances and differential diagnosis. *Radiographics* 2004, 24:985-97. discussion 98
- Khan MA, Hill RP, Van Dyk J: Partial volume rat lung irradiation: an evaluation of early DNA damage. Int J Radiat Oncol Biol Phys 1998, 40:467-76.
- Morgan GW, Breit SN: Radiation and the lung: a reevaluation of the mechanisms mediating pulmonary injury. Int J Radiat Oncol Biol Phys 1995, 31:361-9.
- Eckert F, Muller AC: SCLC extensive disease--treatment guidance by extent or/and biology of response? Radiat Oncol 2008, 3:33.
- Sedelnikova OA, Nakamura A, Kovalchuk O, Koturbash I, Mitchell SA, Marino SA, Brenner DJ, Bonner WM: DNA double-strand breaks form in bystander cells after microbeam irradiation of three-dimensional human tissue models. *Cancer Res* 2007, 67:4295-302.
- 19. Prise KM, O'Sullivan JM: Radiation-induced bystander signalling in cancer therapy. Nat Rev Cancer 2009, 9:351-60.
- 20. Kim JY, Kim YS, Kim YK, Park HJ, Kim SJ, Kang JH, Wang YP, Jang HS, Lee SN, Yoon SC: The TGF-betal dynamics during radiation therapy and its correlation to symptomatic radiation pneumonitis in lung cancer patients. *Radiat Oncol* 2009, **4**:59.
- 21. Schuring D, Hurkmans CW: Developing and evaluating stereotactic lung RT trials: what we should know about the influence of inhomogeneity corrections on dose. *Radiat Oncol* 2008, 3:21.
- 22. Milano MT, Constine LS, Okunieff P: Normal tissue toxicity after small field hypofractionated stereotactic body radiation. *Radiat Oncol* 2008, **3:**36.
- Yamashita H, Nakagawa K, Nakamura N, Koyanagi H, Tago M, Igaki H, Shiraishi K, Sasano N, Ohtomo K: Exceptionally high incidence of symptomatic grade 2-5 radiation pneumonitis after stereotactic radiation therapy for lung tumors. *Radiat Oncol* 2007, 2:21.

